Pelvic Floor Muscles



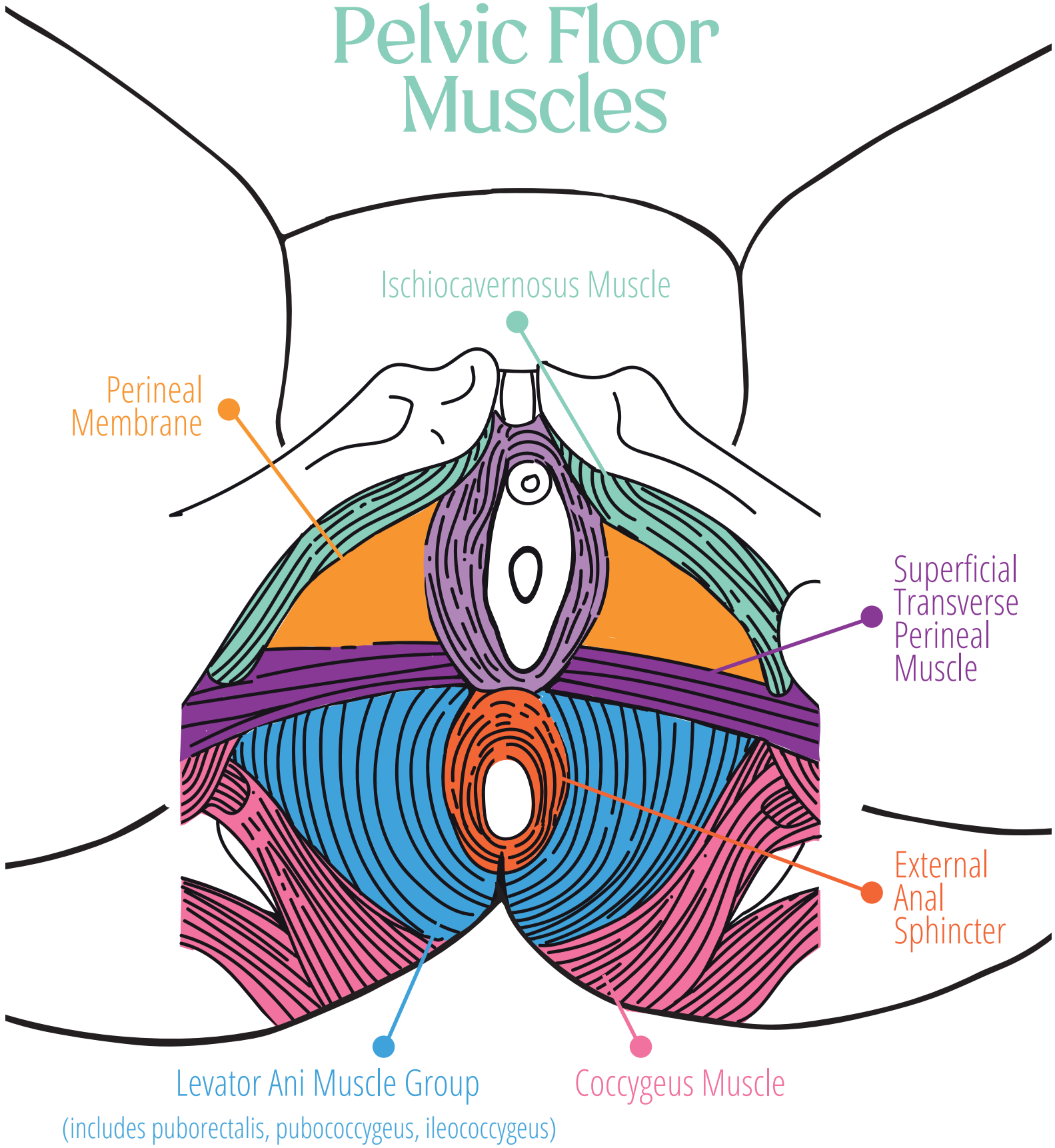

Ischioavernosus Muscle

Perineal Membrane

Superficial Transverse Perineal Muscle

External Anal Sphincter

Levator Ani Muscle Group

Coccygeus Muscle

(includes puborectalis, pubococcygeus, ileococcygeus)



Hormonally
know your body

For more free posters and many more free resources visit us at hormonally.org

